

## Fasciotomy Closure

### History

Closure of a forearm fasciotomy following embolectomy on an eighty-nine-year-old male taking anti-coagulants. No complications and no surgery performed to close the wound.



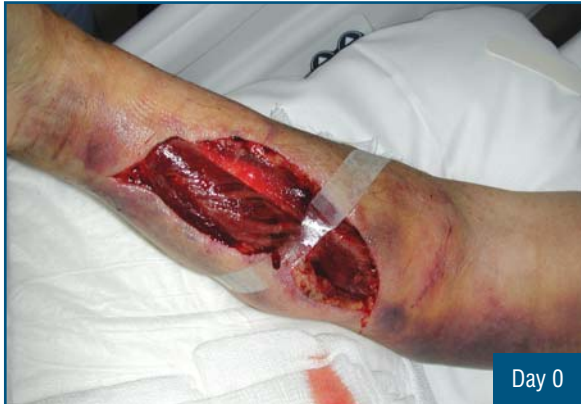

Arm wound 5 days post-fasciotomy, following embolectomy.



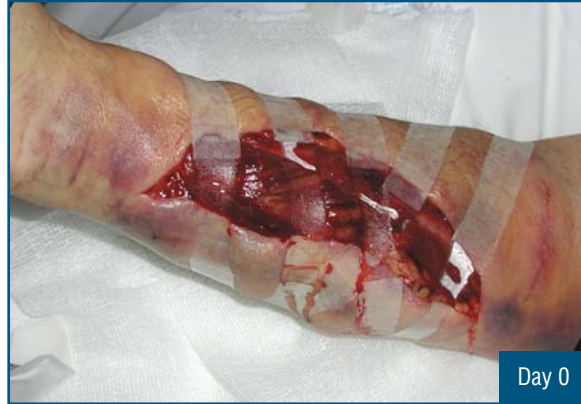

First application of tapes.



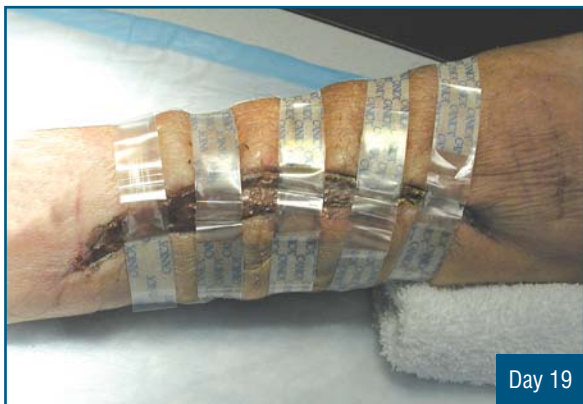

Subsequent application of tapes.



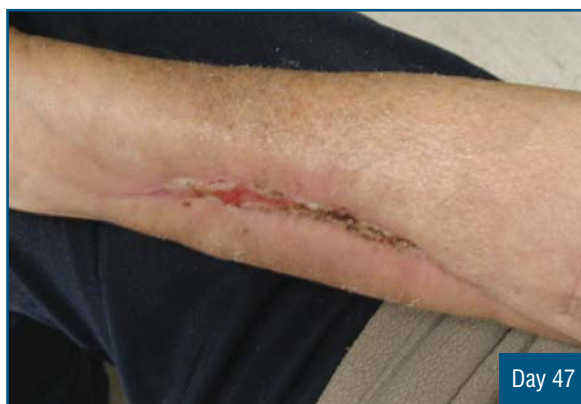

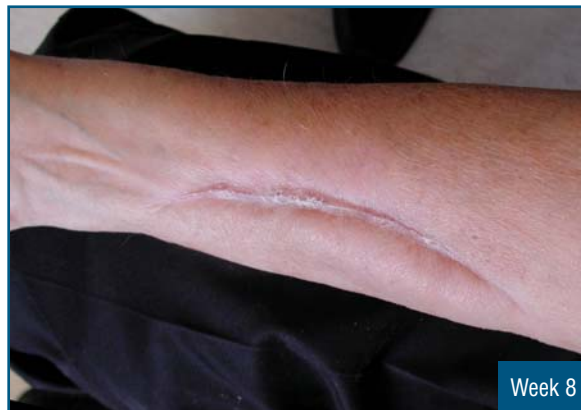

Healed wound.